What is the best diagnosis?

- A. Seborrheic keratosis, irritated
- B. Bowen's disease
- C. Verruca plana
- D. Hidroacanthoma simplex
- E. Eccrine poroma

Seborrheic Keratosis, Irritated

Pearls



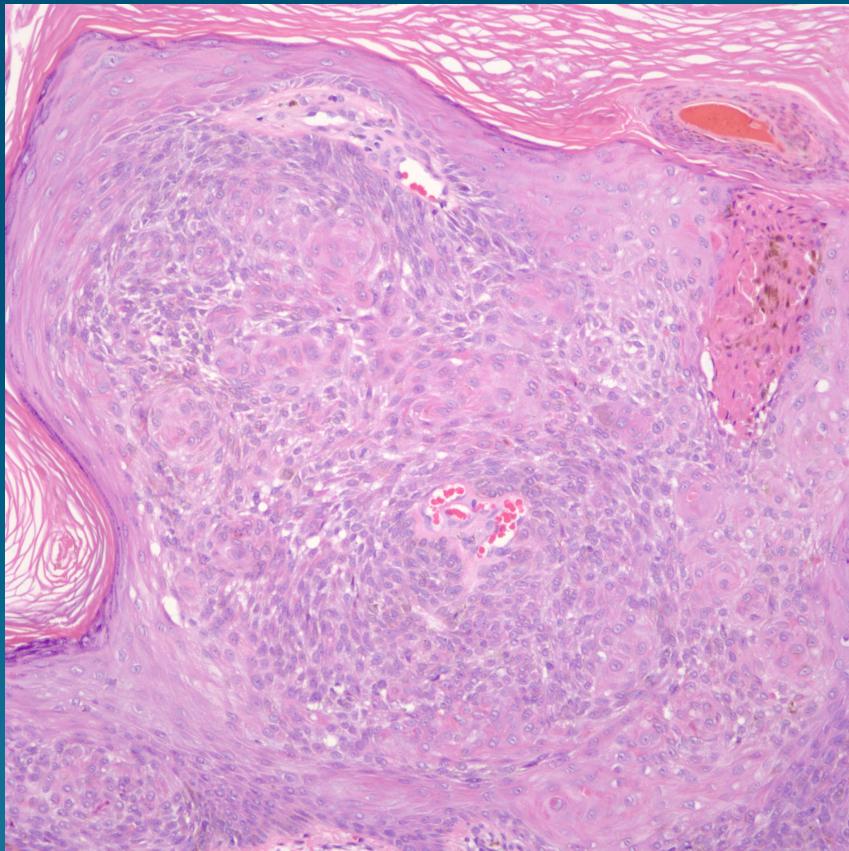

- Characteristic flattened rete ridge pattern with variable epidermal hyperplasia and horn pseudocysts
- Squamous eddies with swirled keratinocytes
- Minimal cytologic atypia of keratinocytes